CASE REPORT Open Access



A case report of an ischaemic stroke, caused by a primary cardiac intimal sarcoma

Joshua Lloyd^{1*}, Navinee Gilliat¹, Graeme Porter¹ and Francesco Pirone²

Abstract

Background Intimal sarcomas are an extremely rare type of primary cardiac malignancy. They most commonly present with symptoms of cardiac dysfunction. We present a case of intimal sarcoma identified without any cardiac signs or symptoms. Cardiac sarcomas historically carry a very poor prognosis.

Presentation A 57-year-old man presented with a sudden onset of left limb weakness and disorientation. MRI brain identified an acute ischaemic stroke in the right anterior temporal lobe. Four months later, he presented again with transient left arm weakness. The patient had a normal cardiovascular examination and ECG. All other initial investigations for cryptogenic stroke were non-contributory. The patient did not initially get an echocardiogram. When this investigation was performed, after his second presentation, a large pedunculated mass was present in his left atrium. This was resected and identified histologically as a primary intimal sarcoma of his left atrium. The patient was treated with post-operative radiotherapy but declined chemotherapy. He recovered well post-operatively but subsequently passed away 14 months after diagnosis.

Conclusions It is possible for primary cardiac malignancies to present with only symptoms of systemic emboli. For this reason, echocardiography is a crucial investigation in cases of cryptogenic stroke. Some stroke guidelines do not definitively support routine echocardiography. Primary intimal cardiac sarcoma is a very rare condition with a poor prognosis. The literature is limited to case reports and optimal management is with surgical resection where possible. The role of post operative radiotherapy and chemotherapy is uncertain.

Keywords Stroke, Intimal sarcoma, Cardiology, Case report, Primary cardiac malignancy

Background

Even as a broader group, primary cardiac malignancies are rare, with 34 cases per 100 million persons. Cardiac sarcomas make up approximately 65% of primary cardiac malignancies [1]. Intimal sarcomas appear to be the rarest subtype of sarcoma, with only a small number ever reported in the literature [2, 3].

pain, oedema, dyspnoea and palpitations [1, 4]. We report a case where the patient presented with purely neurological symptoms, with no clinical clue of his underlying cardiac malignancy. We are aware of only one other case of primary cardiac sarcoma presenting with stroke. In that case it is unclear if there were abnormalities on ECG or cardiovascular examination [2].

Most commonly this malignancy presents with chest

Histologically, intimal sarcoma is identified by poorly differentiated spindle shaped cells that may resemble smooth muscle. These tumours can be difficult to diagnose both histologically and radiologically. This, along with their rarity, mean there are frequently delays in diagnosis [5]. The incidence of cardiac sarcoma is increasing,

¹ Te Whatu Ora Health New Zealand – Bay of Plenty, 829 Cameron Road, Tauranga South, Tauranga 3112, New Zealand

²Te Whatu Ora Health New Zealand – Waikato, 183 Pembroke Street, Hamilton 3204, New Zealand



© The Author(s) 2023. **Open Access** This article is licensed under a Creative Commons Attribution 4.0 International License, which permits use, sharing, adaptation, distribution and reproduction in any medium or format, as long as you give appropriate credit to the original author(s) and the source, provide a link to the Creative Commons licence, and indicate if changes were made. The images or other third party material in this article are included in the article's Creative Commons licence, unless indicated otherwise in a credit line to the material. If material is not included in the article's Creative Commons licence and you rintended use is not permitted by statutory regulation or exceeds the permitted use, you will need to obtain permission directly from the copyright holder. To view a copy of this licence, visit http://creativeccommons.org/licenses/by/4.0/. The Creative Commons Public Domain Dedication waiver (http://creativecommons.org/publicdomain/zero/1.0/) applies to the data made available in this article, unless otherwise stated in a credit line to the data.

^{*}Correspondence: Joshua Lloyd Joshua lloyd@bopdhb.govt.nz

so clinicians may be faced with this condition in the future [1].

Most previous cases have been treated with surgical resection, where possible. There is a possible role for radiotherapy or systemic chemotherapy. Management can be very difficult, with very few previous cases to judge whether radiotherapy or chemotherapy have any benefit. The prognosis of this condition is extremely poor, with mean survival quoted as being between 3 and 12 months [2].

Case presentation

Presentation

A fit 57-year-old building inspector presented, by ambulance, with sudden onset left limb weakness and "shaking", associated with confusion. The symptoms lasted minutes and had resolved before arrival to the Emergency Department. He had a background of homozygous ZZ phenotype alpha-1-antitrypsin deficiency with associated mild bi-basal bronchiectasis and a distant background of a resected melanoma.

Four months later, he presented again with a sudden onset of episodes of left arm weakness. The episodes lasted several minutes, with complete resolution in between, over a period of eight hours. He had no other neurological, cardio-respiratory, or systemic symptoms of note. His neurological and cardio-respiratory examination was normal.

Investigations

The patient's most recent imaging prior to this presentation was a CT chest from 3 years earlier, which

showed mid to lower zone panlobular emphysematous change with associated bronchiectasis and no obvious cardiac abnormality.

At the initial presentation the patient had unremarkable basic bloods. Baseline ECG and 72 h of continuous ECG monitoring demonstrated no atrial fibrillation or other arrhythmia. CT and CTA of head and neck showed normal appearance of intra and extracranial arteries with no significant atherosclerotic disease. MRI brain revealed acute right anterior temporal lobe infarction (Fig. 1).

Given the higher incidence of ANCA associated vasculitis in patients with alpha 1 antitrypsin deficiency, a vasculitis screening panel was sent. This was still pending at the time of discharge, but eventually returned as negative.

When the patient re-presented with further episodes of left sided weakness, repeat MRI brain showed a small focus of acute restricted diffusion at the left superior temporal gyrus and gliosis at the site of the previous temporal infarct (Fig. 2).

Repeat CTA of head and neck, telemetry and vasculitis screen did not reveal any clear cause for ischaemic stroke. His ECG showed normal sinus rhythm.

Echocardiography was not performed at the patient's first presentation, based on our interpretation of local guidelines [6, 7]. This is explained further in the discussion. When echocardiography was performed at the patient's second presentation, it revealed a very large pedunculated mobile mass approximately 65×35 mm which filled the left atrium and prolapsed through the mitral valve (Fig. 3).

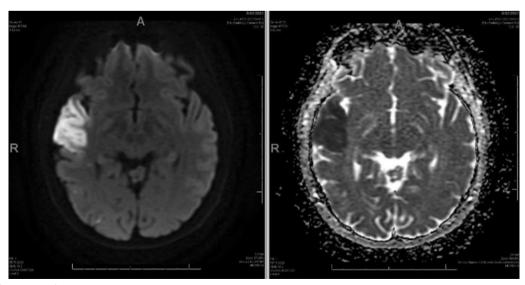

Fig. 1 MRI brain at initial presentation

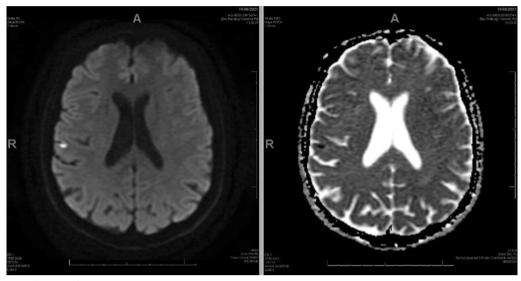

Fig. 2 MRI brain at the second presentation

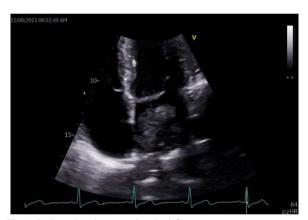

Fig. 3 Pedunculated mass within the left atrium

CT chest/abdomen/pelvis subsequently showed a left atrial lesion with extension into bilateral inferior pulmonary veins and left ventricle and several enlarged retrocardiac lymph nodes. There was no evidence of any other lesion.

Treatment

The patient underwent a left atrial mass excision on the third day of his second admission. (Fig. 4).

The histology was reported as 90 mm pleomorphic spindle cell tumour. (Fig. 5) Tumour was seen to the inked margin.

He recovered well. He was discharged on the thirteenth post-operative day.

After discussion at the national sarcoma multi-disciplinary meeting, this was felt to be an intimal sarcoma. The

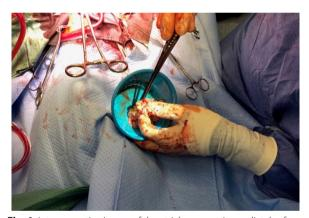

Fig. 4 Intra-operative image of the atrial sarcoma, immediately after resection

patient underwent outpatient post-operative radiotherapy to the sarcoma site. He received 3 months of warfarin and aspirin post operatively and then moved to aspirin monotherapy.

Outcome and follow up

The patient recovered well from this treatment. He returned to work, with a Modified Rankin Score of 0. Three-monthly echocardiographs and CT chest, abdomen and pelvis did not show any evidence of disease recurrence. Despite these reassuring investigations, the patient presented acutely to the emergency department 14 months after his diagnosis with symptoms of a small bowel obstruction. CT of his abdomen identified

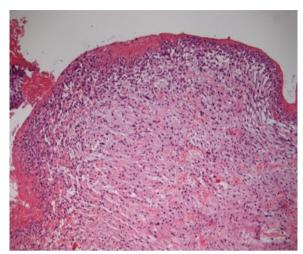

Fig. 5 Hematoxylin and eosin staining of a section of the excised mass, at $40 \times$ magnification. Pleomorphic spindle cells within a myxoid background are seen below the eroded endothelial layer, accompanied by a surface fibrinous exudate

probable metastatic disease. He passed away several days later in hospital.

Discussion

Very few cases of primary intimal sarcoma have been previously reported. While previous cases have tended to present with signs of cardiac dysfunction [1, 8], this case did not have any signs to indicate his underlying cardiac malignancy.

Other, more common forms of left atrial tumours such as left atrial myxoma are recognized as "high risk" for embolization by consensus [9]. There are reports of other subtypes of cardiac sarcoma presenting with stroke [4, 10]. It is therefore reasonable to consider that our patient's neurological symptoms were embolic.

This patient had a normal cardiovascular history and examination, as well as normal ECGs and cardiac monitoring. He had no known risk factors for cardiovascular disease. Despite this, he had an underlying primary cardiac malignancy.

Echocardiography was crucial in establishing this diagnosis. Current Royal College of Physicians stroke guidelines recognize the importance of echocardiography in stroke, however in the "Choosing Wisely" section, they say to NOT perform echocardiograms routinely. They suggest selecting patients with history of structural cardiac disease or abnormal physical or ECG findings [6]. Our case did not meet these criteria. The Australasian stroke guidelines, adopted by our institute, suggest echocardiography considering "based on an individual patient factors" [7]. While you could make an argument that

these guidelines support echocardiography, they are not completely clear.

Subsequent to this case, we strongly advocate for performing echocardiography as a first line investigation in cryptogenic stroke, even in the absence of any cardiac signs. This may lead to earlier identification and more successful treatment of these rare cardiac malignancies. We suggest that local clinicians follow guidelines released by the Cardiac Society of Australian and New Zealand. They are more definite with their recommendation for echocardiography. They suggest transthoracic echocardiography for all cryptogenic stroke in people under 60 years-old [8].

Cardiac sarcomas generally carry a very poor prognosis. One year survival is only 47%. Three-year survival is 21% [1]. Intimal sarcomas as a subtype appear to have even poorer outcomes, with mean survival between 3 and 12 months [2]. Treatment with surgical resection and post operative radiotherapy, in our case, led to the patient having a period of good quality of life and no macroscopic evidence of disease. Sadly, he later died due to disease recurrence in the abdomen, 14 months after diagnosis and resection. It is difficult to establish optimal treatment in this disease given its high malignant potential and rarity.

Despite their extreme rarity, the incidence of cardiac sarcomas is increasing. [1] It is possible clinicians may come across them in the future.

Learning points

- In cases of cryptogenic stroke, even in the absence of cardiac symptoms and signs, trans-thoracic echo should be considered.
- Cardiac malignant tumours most commonly present with chest pain, dyspnoea and decompensated heart failure. They can present with symptoms of systemic emboli only, with no cardiac history or physical signs.
- The management of primary cardiac malignancy is complex and involves a large range of specialist services. Surgical resection, where possible, is the mainstay of treatment.
- In general, the prognosis of a primary intimal cardiac sarcoma is poor, based on a small number of case studies.

Acknowledgements

Dr Michelle Head, Oncologist was involved in reviewing ongoing management and considering the role of chemotherapy. Dr Michael Arendse, Pathologist reviewed and provided description of histology.

Author contributions

JL was the major contributor to writing the manuscript and was involved in part of the team caring for the patient. NG was the consultant who the patient

was originally admitted under and who organised his initial management and investigation. NG had ongoing role following up the patient. NG contributed to some of the writing of the manuscript. GP reported the echocardiogram and arranged transfer for cardiac surgery. He had a role in the writing of the manuscript. He was part of the patients ongoing follow up. FP was the surgeon who resected the malignancy. All authors read and approved the final manuscript.

Funding

Not Applicable.

Availability of data and materials

Data sharing is not applicable to this article as no datasets were generated or analysed during the current study.

Declarations

Ethics approval and consent to participate

Written informed patient consent. Ethics committee approval Not applicable.

Consent for publication

We have written informed consent from the patient (before he passed away) to publish his case and associated investigations.

Competing Interests

The author's declare no competing interests.

Received: 14 November 2022 Accepted: 24 January 2023 Published online: 01 February 2023

References

- Oliveira G, Al-Kindi S, Hoimes C, et al. Characteristics and survival of malignant cardiac tumors. Circulation. 2015;132(25):2395–402.
- 2. Moeri-Schimmel R, Pras E, Desar I, et al. Primary sarcoma of the heart: case report and literature review. J Cardiothorac Surg. 2020;15(1):1–6.
- Ibrahim A, Luk A, Singhal P, et al. Primary intimal (spindle cell) sarcoma
 of the heart: a case report and review of the literature. Case Rep Med.
 2013;2013:1–5.
- Barreiro M, Renilla A, Jimenez J, et al. Primary cardiac tumors: 32 years of experience from a Spanish tertiary surgical center. Cardiovasc Pathol. 2013;22(6):424–7.
- Ho K, Yatham K, Seno R, Sultan O. A case report of primary cardiac intimal sarcoma presenting with atrial fibrillation and a left atrial mass. Eur Heart J Case Rep. 2021;5(11):ytab410.
- Intercollegiate Stroke Working Party. National clinical guideline for stroke, 5th edn. London: Royal College of Physicians; 2016, Choosing Wisely; p. xvii.
- Stroke Foundation. Australian and New Zealand Clinical Guidelines for Stroke Management. Melbourne; 2017. Chapter 2, Early assessment and diagnosis; [cited 2022 March 21]; Available from: https://informme.org.au/ guidelines/clinical-guidelines-for-stroke-management.
- Sasse A, O'Meeghan T, Anscombe R, et al. Appropriateness Guideline for Adult Echocardiography (New Zealand). Wellington: Cardiac Society of Australia and New Zealand; 2017. Stroke - Cardiac source of embolism; [cited 2022 March 21]; p. 12. Available from: https://cardiacsociety.org.nz/ wp-content/uploads/Echo-Appropriateness-Guidelines-NZ.pdf.
- 9. Ay H, Furie K, Singhal A, et al. An evidence-based causative classification system for acute ischemic stroke. Ann Neurol. 2005;58(5):688–97.
- 10. Pickering L, Cox I, Pandha H. Left atrial sarcoma presenting as cerebral infarction. Lancet Oncol. 2001;2(11):705–6.

Publisher's Note

Springer Nature remains neutral with regard to jurisdictional claims in published maps and institutional affiliations.

Ready to submit your research? Choose BMC and benefit from:

- fast, convenient online submission
- $\bullet\,$ thorough peer review by experienced researchers in your field
- rapid publication on acceptance
- support for research data, including large and complex data types
- gold Open Access which fosters wider collaboration and increased citations
- maximum visibility for your research: over 100M website views per year

At BMC, research is always in progress.

Learn more biomedcentral.com/submissions

